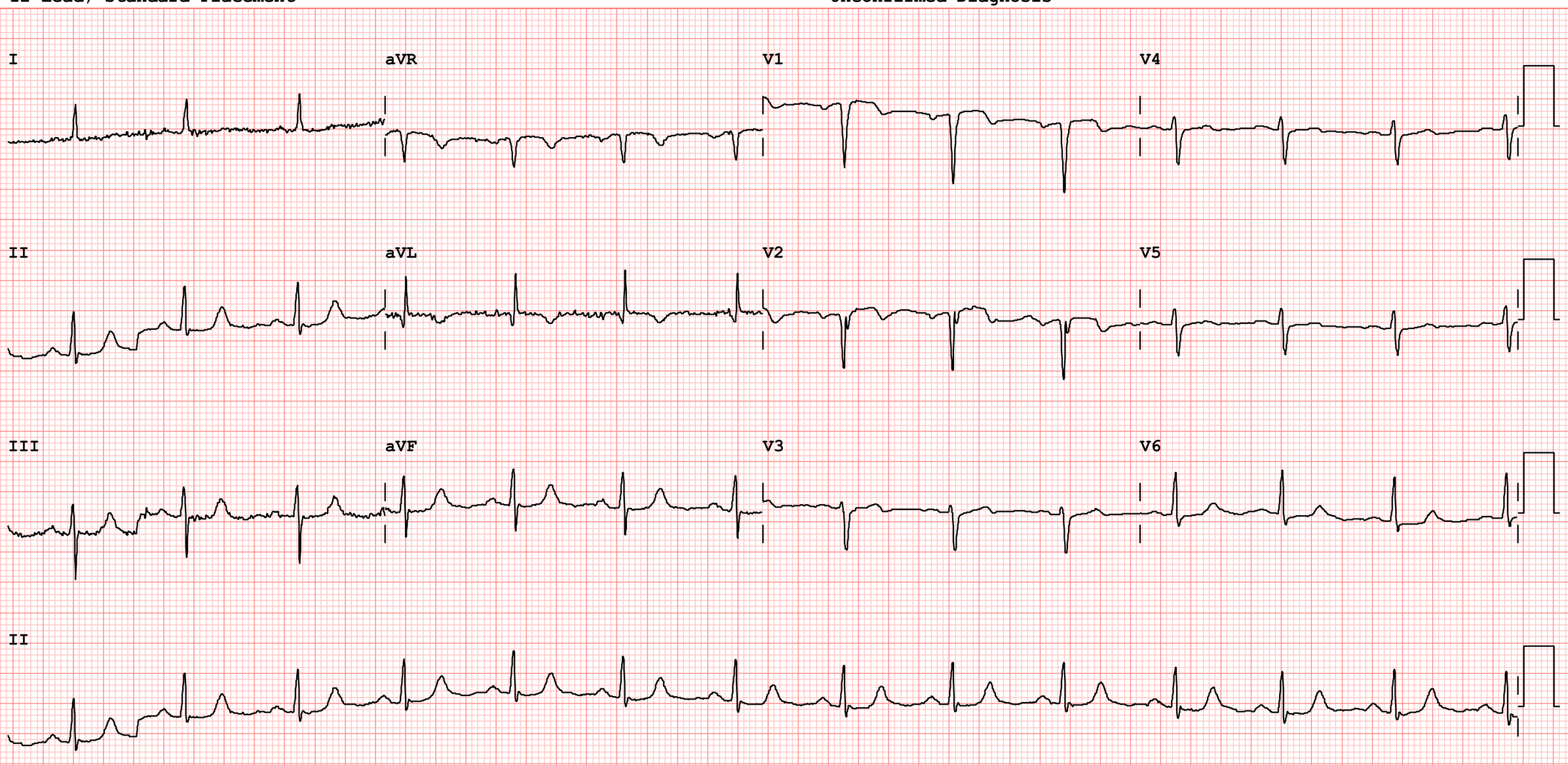
**CHELUPURI KANAKAIAH** 30/08/2022 11:29:29

55 Years Male SRINIVASA HEART CENTRE,HNK,WGL.

| | | |
|---|---|---|
| Rate | 83 | . SINUS RHYTHM.....normal P axis, V-rate 50- 99 |
| RR | 723 | . PROBABLE ANTEROSEPTAL INFARCT, RECENT.....Q, ST>0.15mV, T neg, V1-V2 |
| PR | 152 | . BASELINE WANDER IN LEAD(S) V1 |
| QRSD | 98 | |
| QT | 365 | |
| QTcB | 429 | |
| QTcF | 407 | |
| --AXIS-- | | |
| P | 83 | |
| QRS | 54 | |
| T | 94 | |

- ABNORMAL ECG -

12 Lead; Standard Placement Unconfirmed Diagnosis




Device: Speed: 25 mm/sec Limb: 10 mm/mV Chest: 10.0 mm/mV F 60~ 0.15-150 Hz 100B CL P?